Peter Reilich

# Einführung in die Präparation I

Hirnhäute – Liquorsystem –  
Arterien - Oberflächentopographie

- Präparationsschritt I:  
Inspektion der Hirnhäute
- Präparationsschritt II:  
Inspektion der Zisternen
- Präparationsschritt III:  
Inspektion der Hirnarterien,  
Präparation des Circulus arteriosus Willisii
- Präparationsschritt IV:  
Lappengliederung, Identifikation von Gyri und Sulci

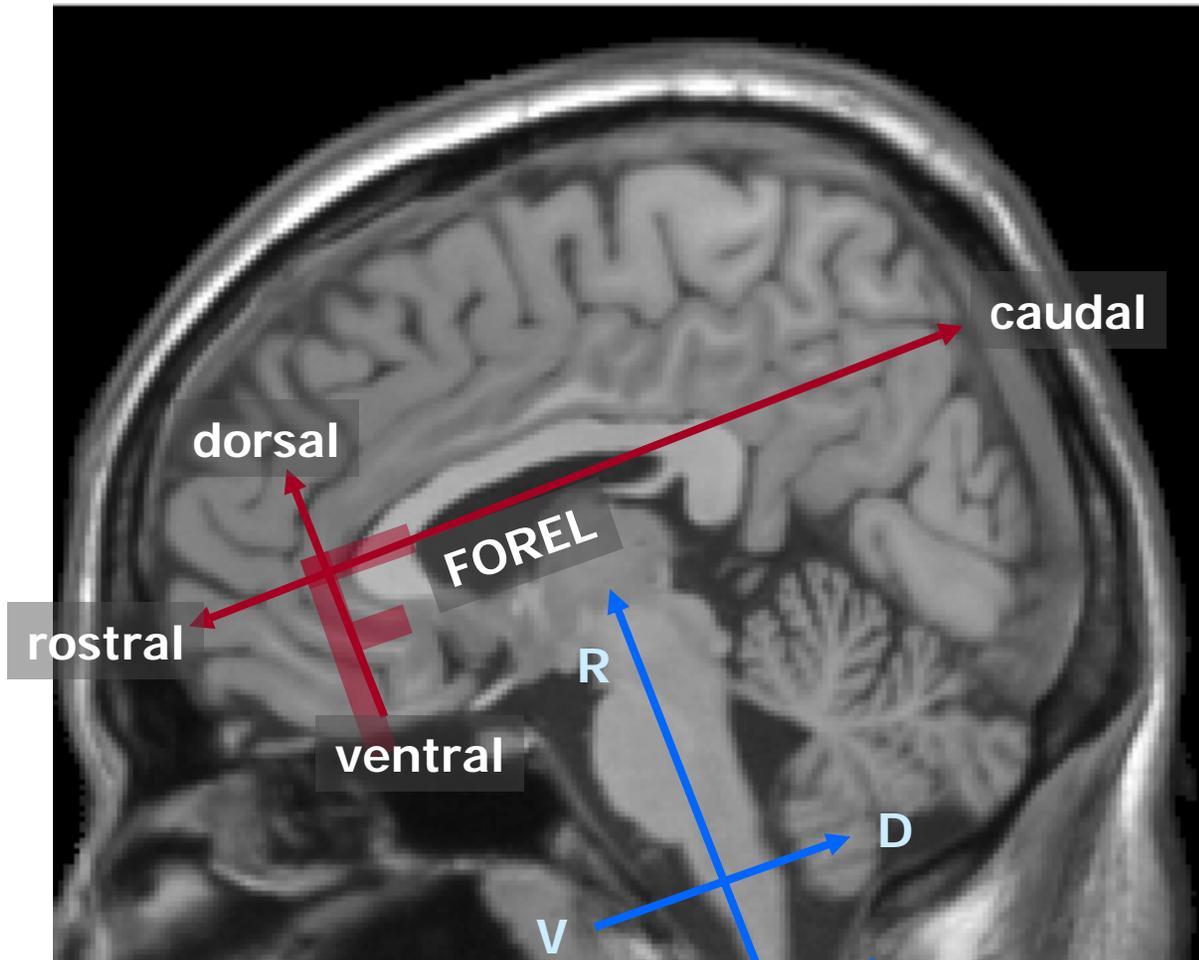

**Forel-**  
**Meynert-** Achse

# Sinus sagittalis superior

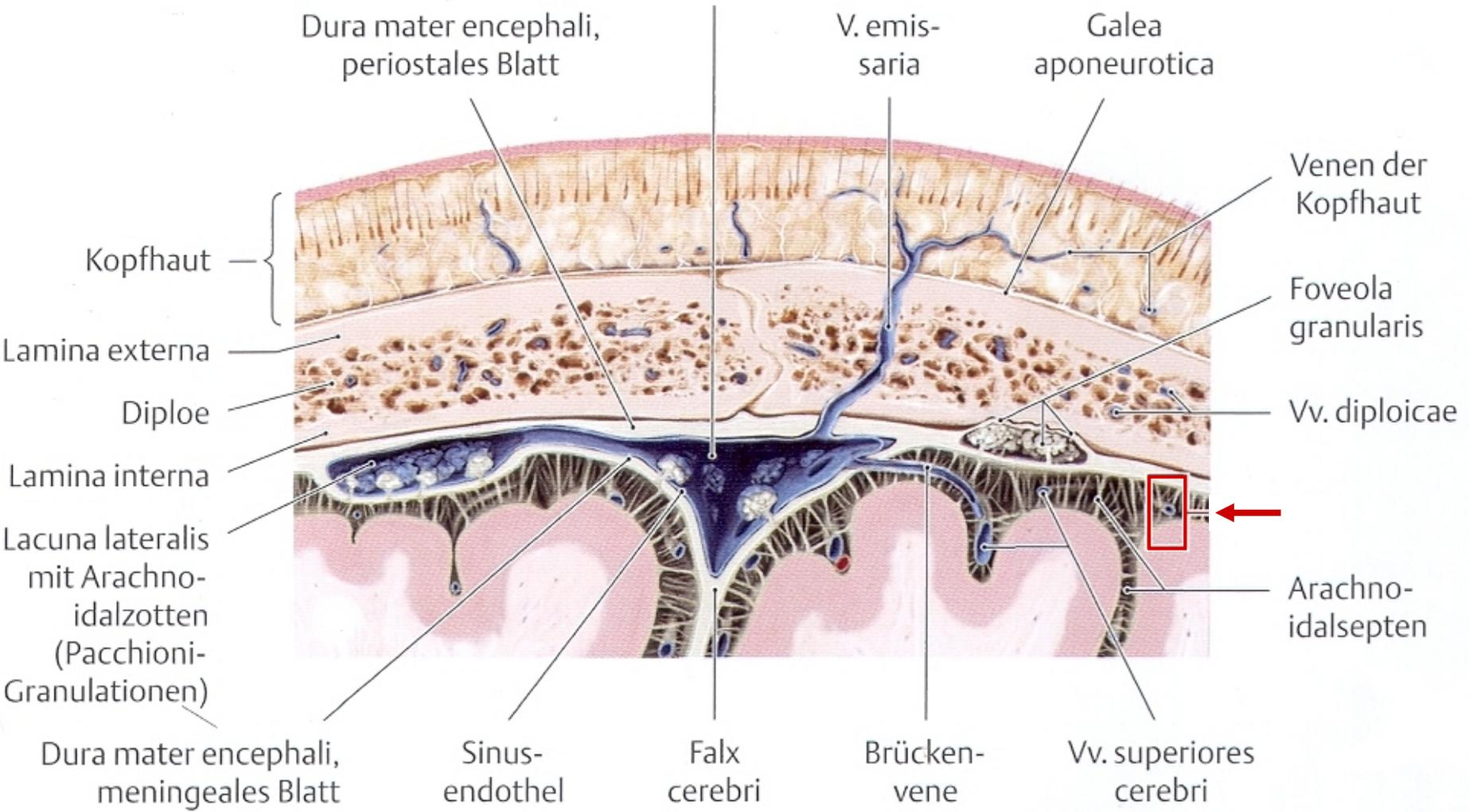

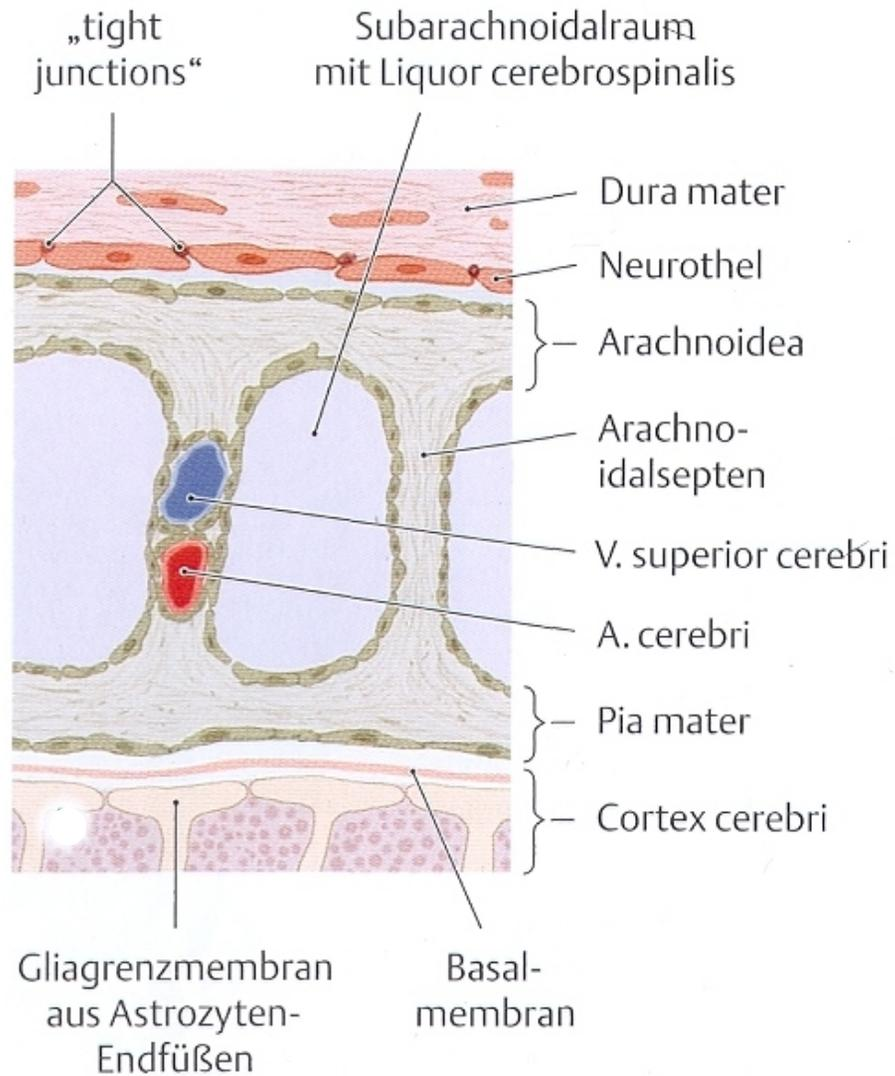

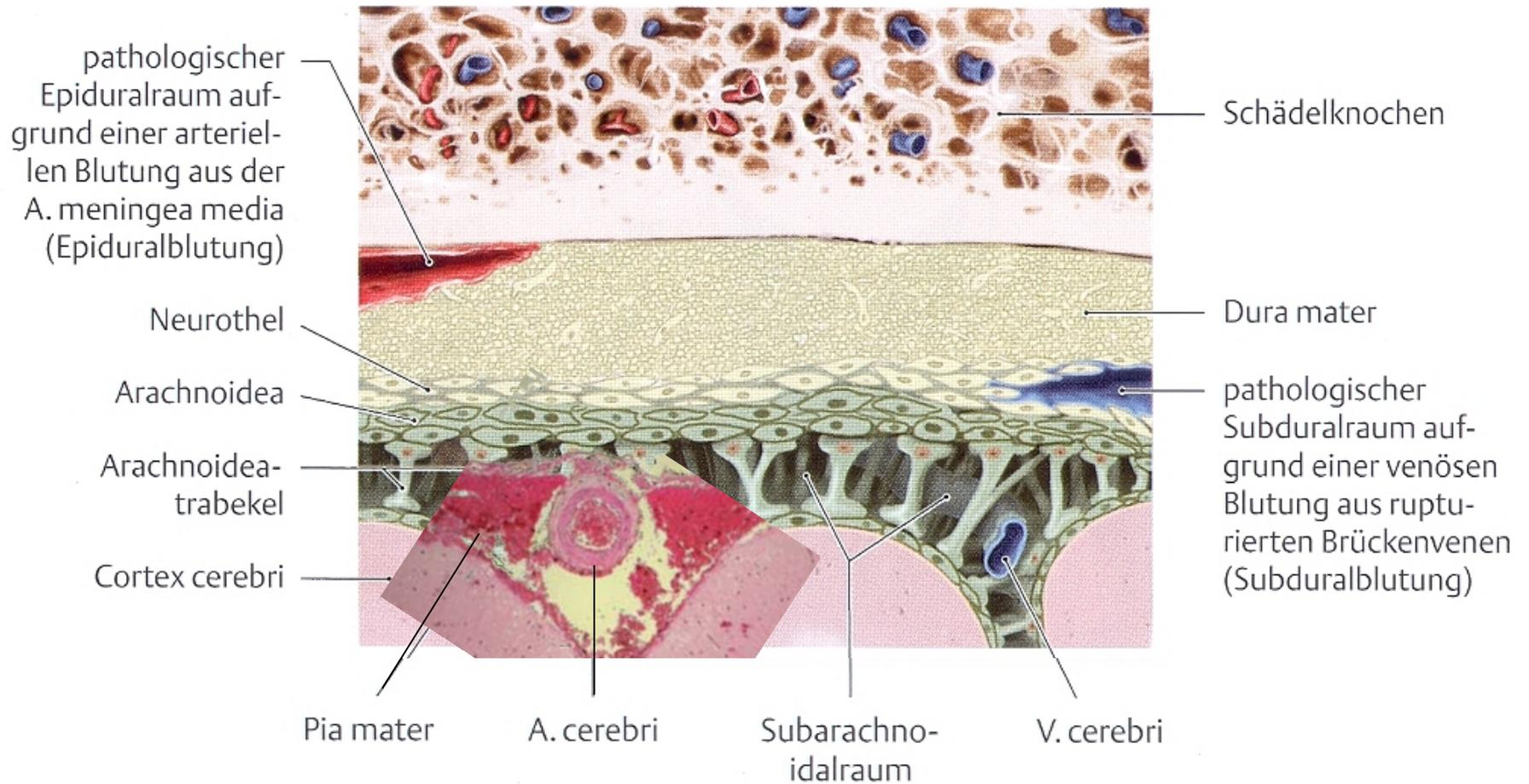

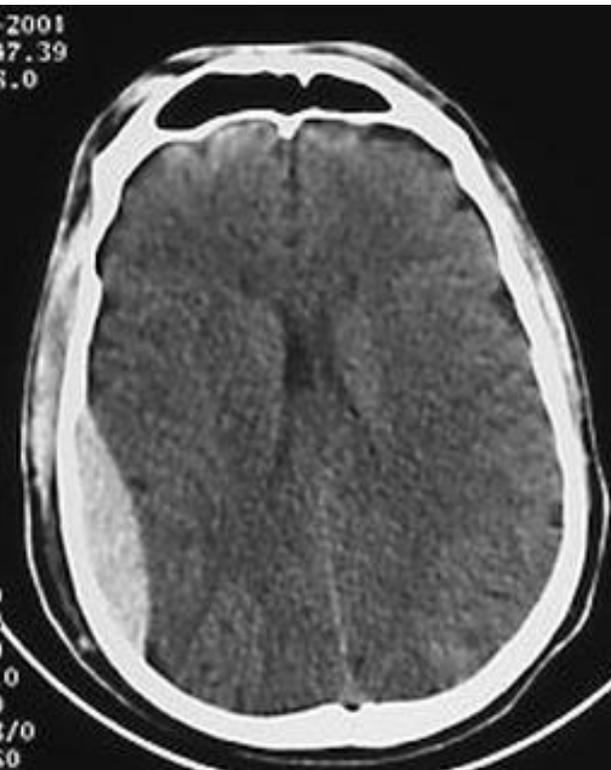

epidural



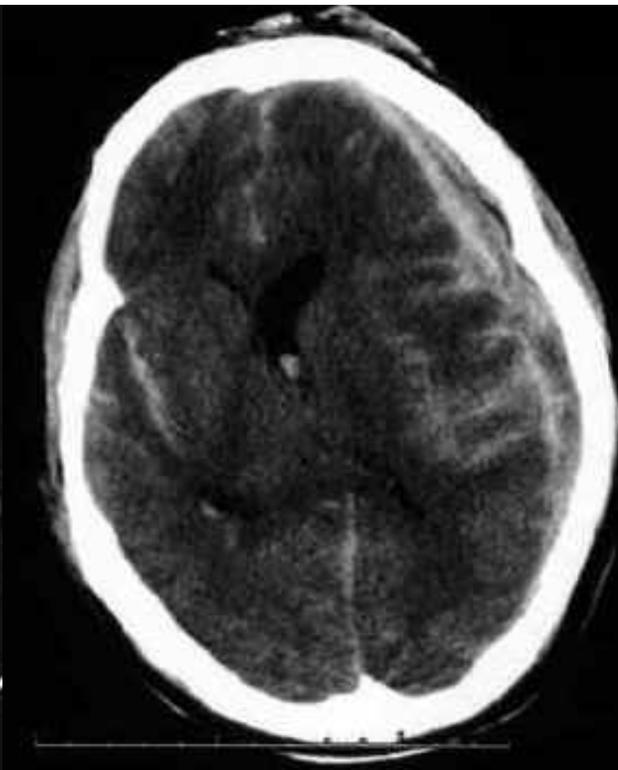

subdural

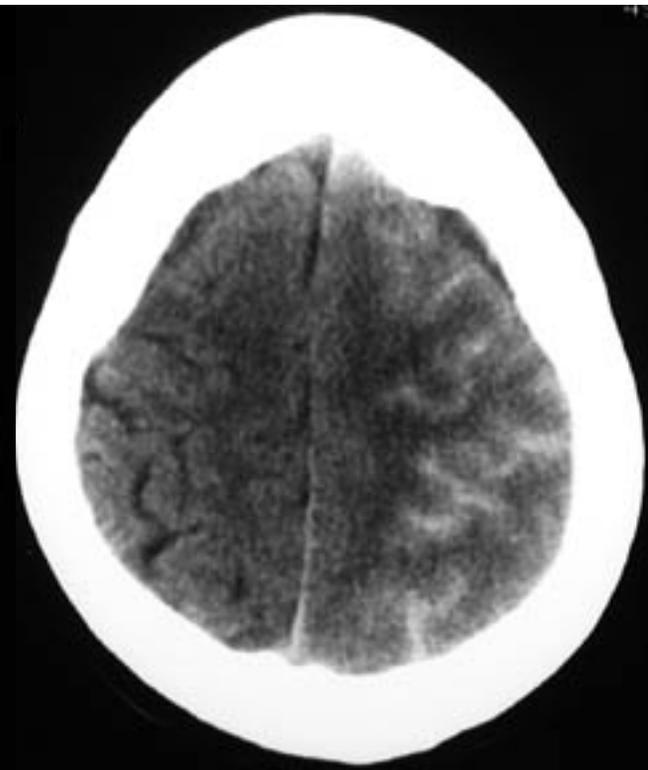

subarachnoidal



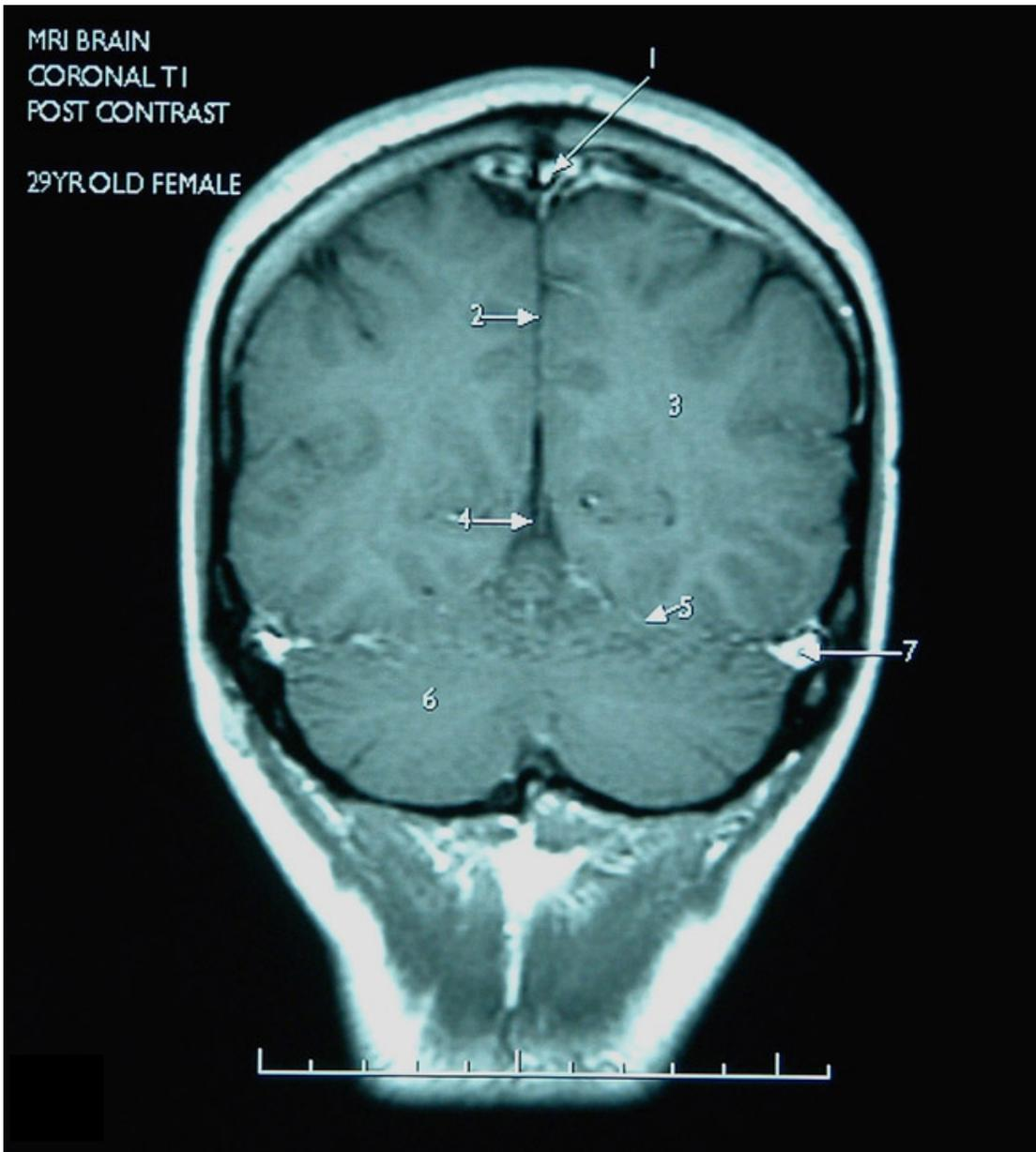

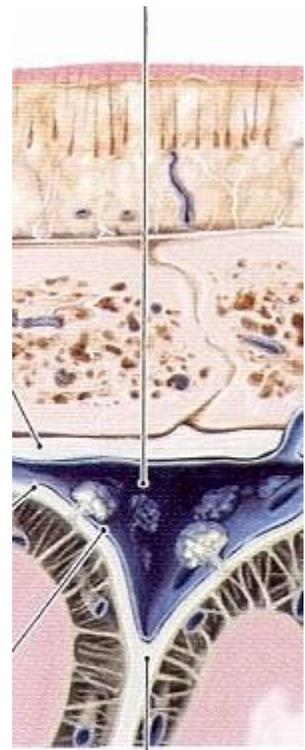

Falx  
cerebri





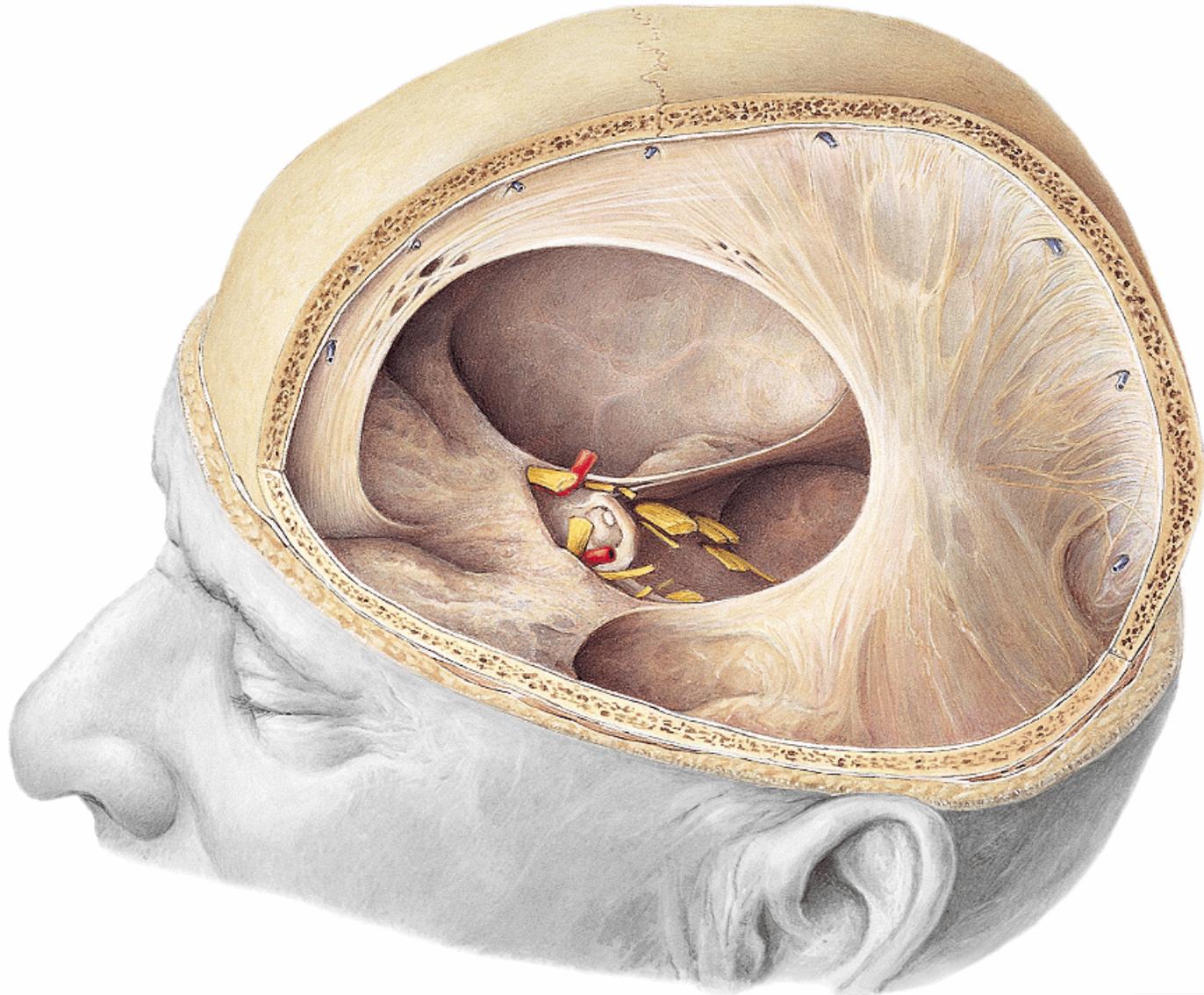

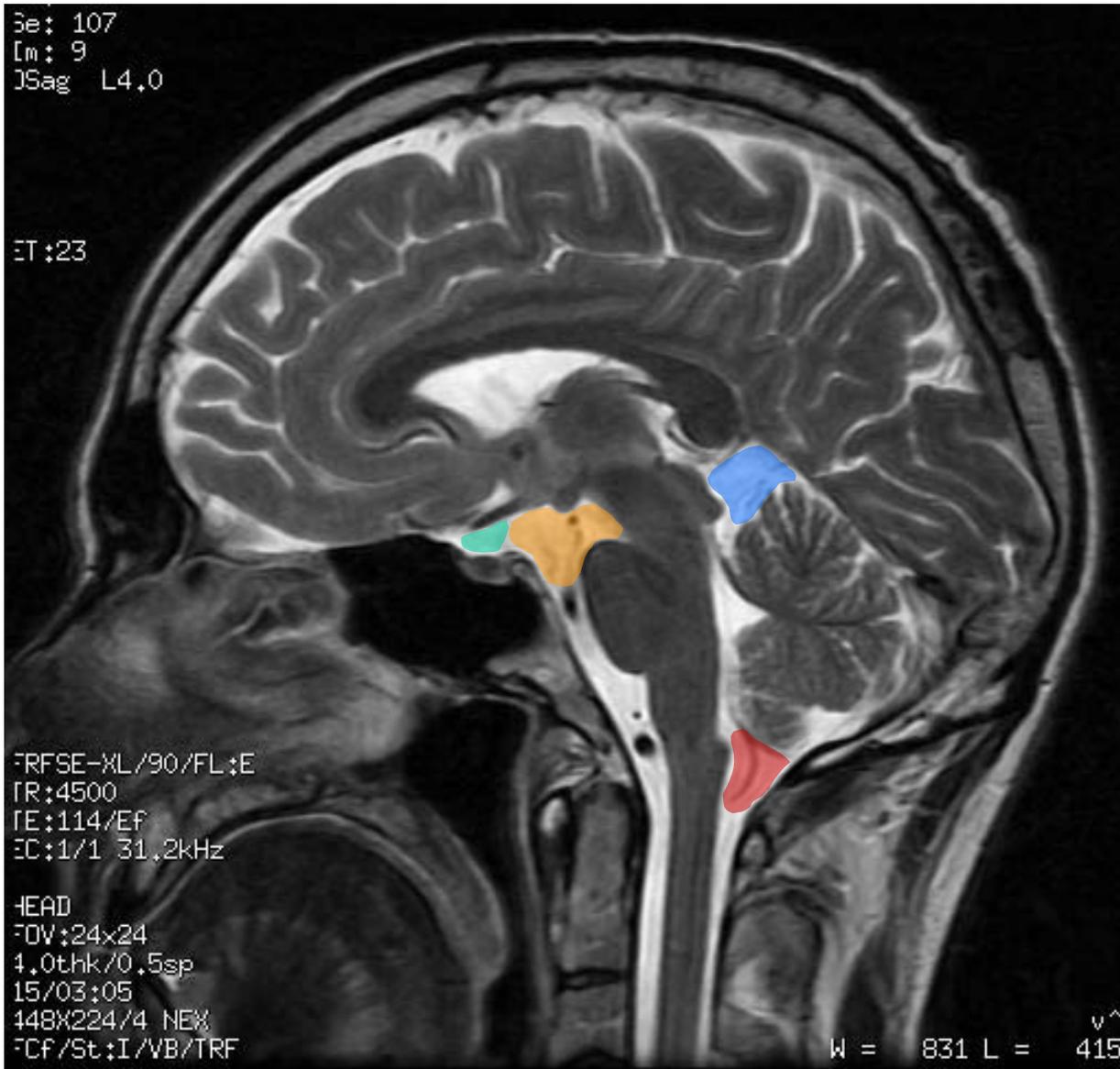

Cisterna

ambiens

cerebellomedull.

interpeduncul.

chiasmatis

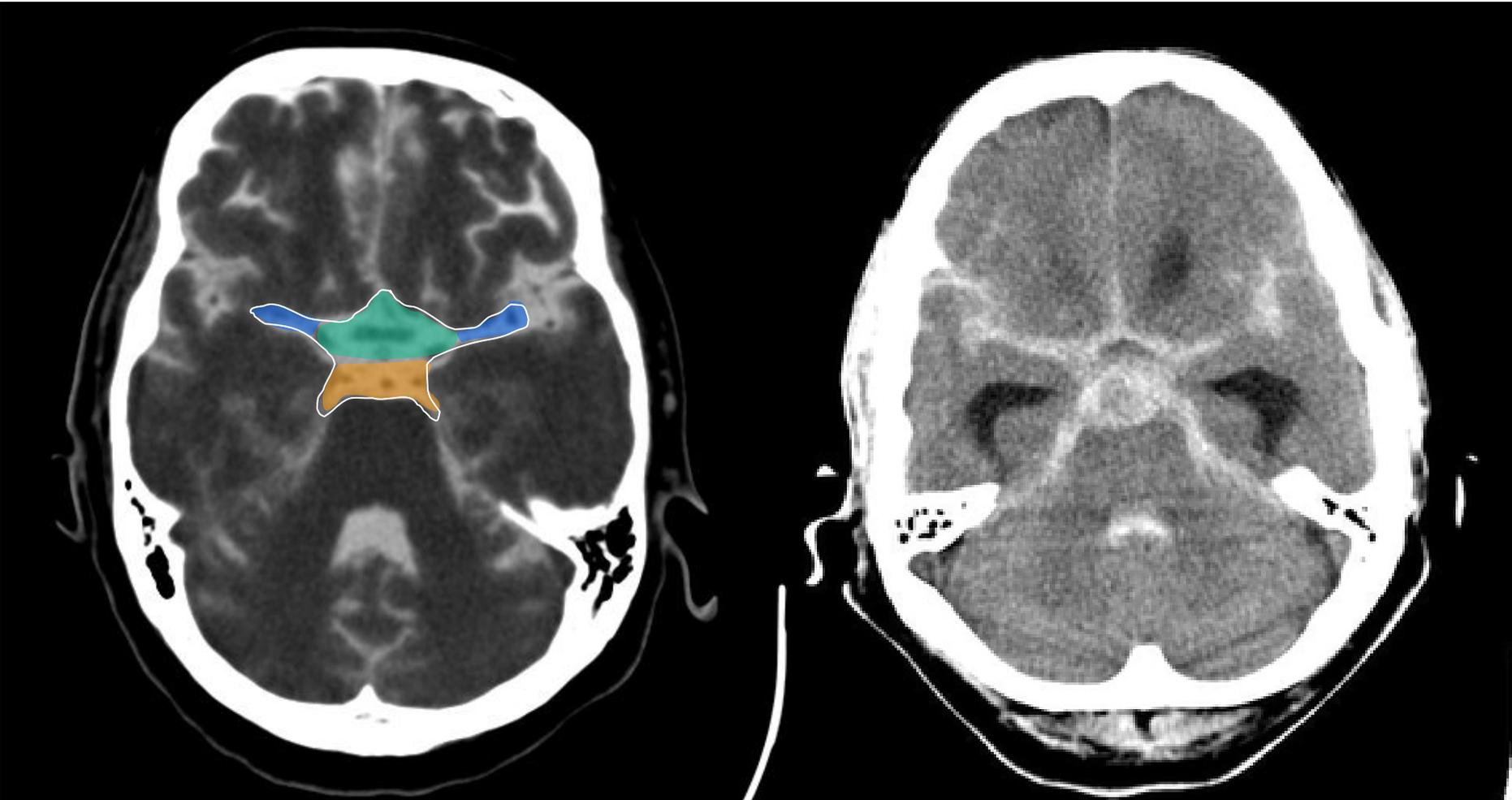

Zisternographie

SAB

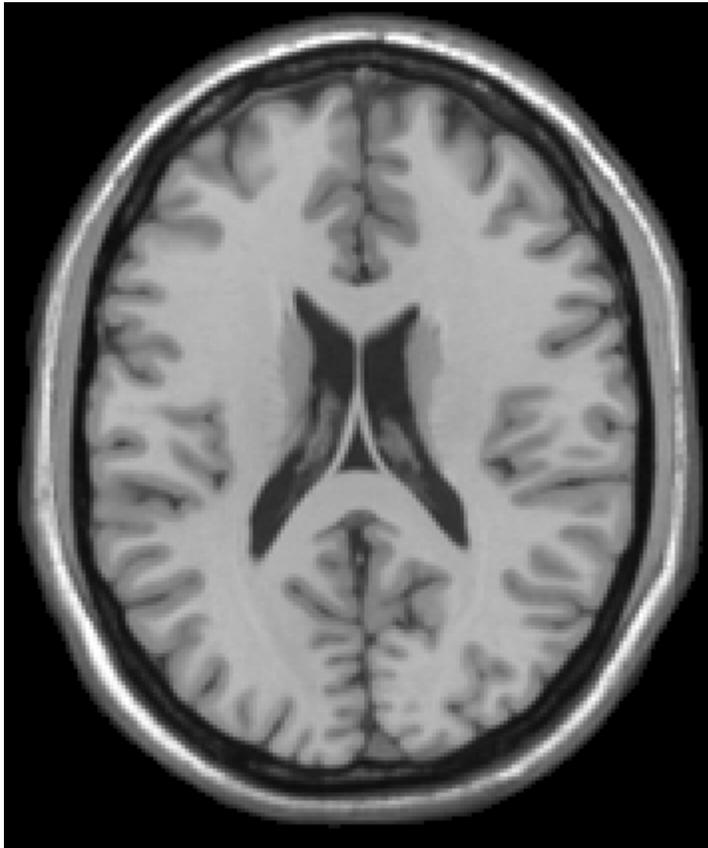

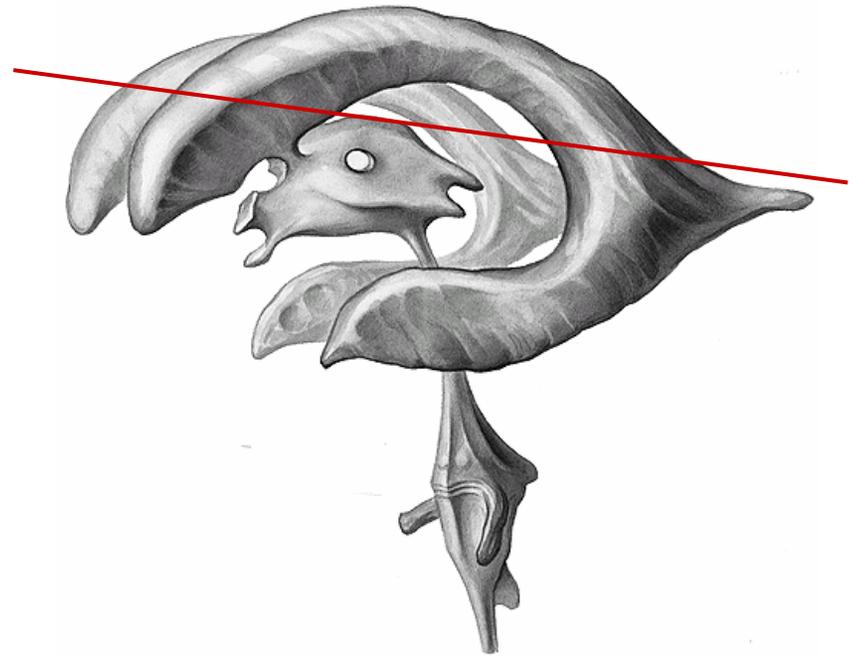

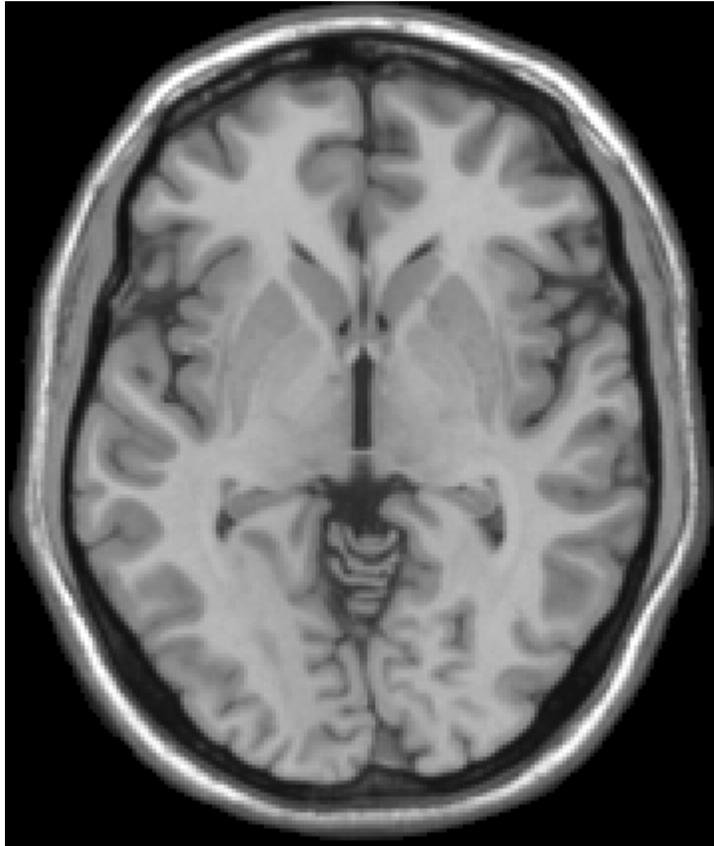

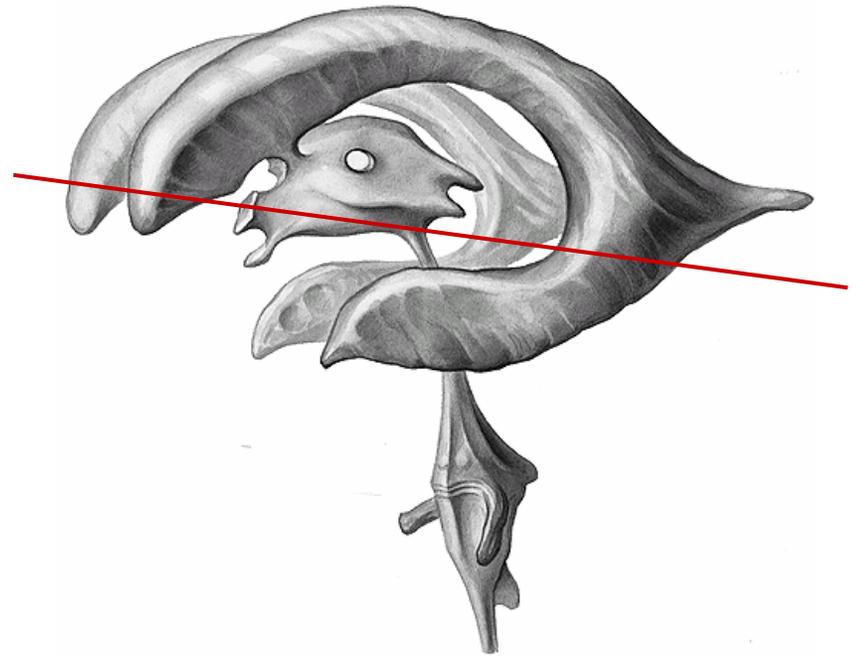

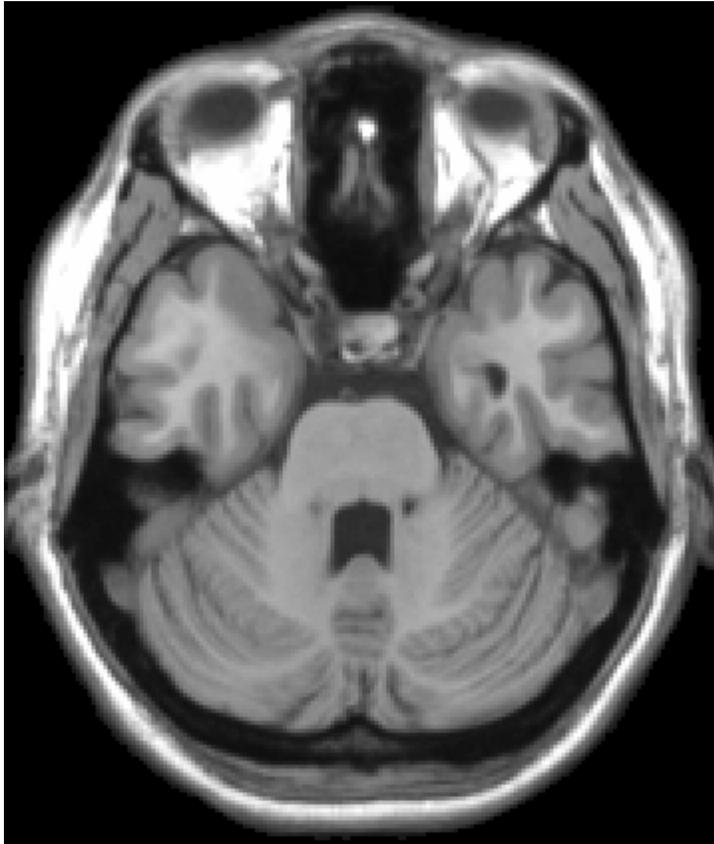

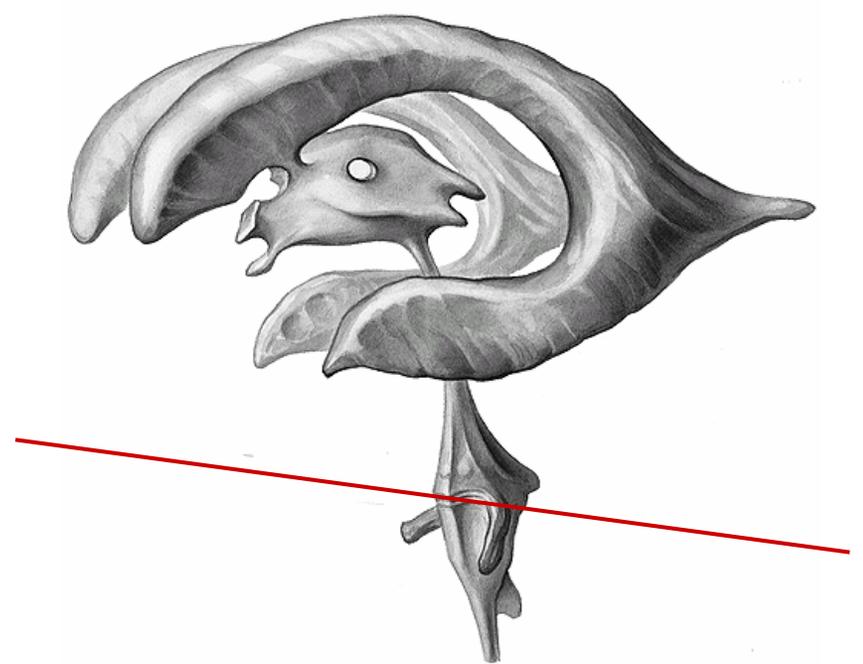

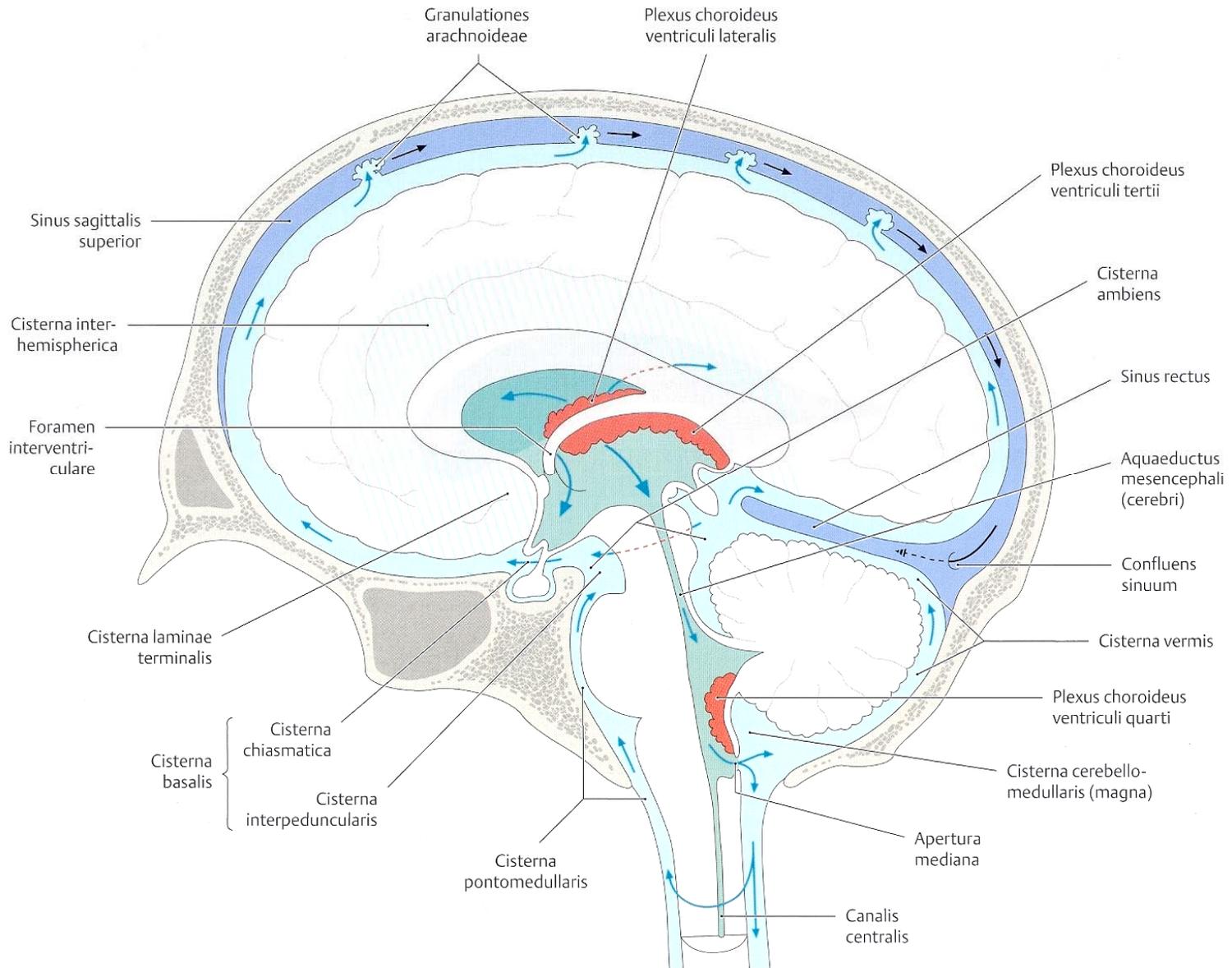

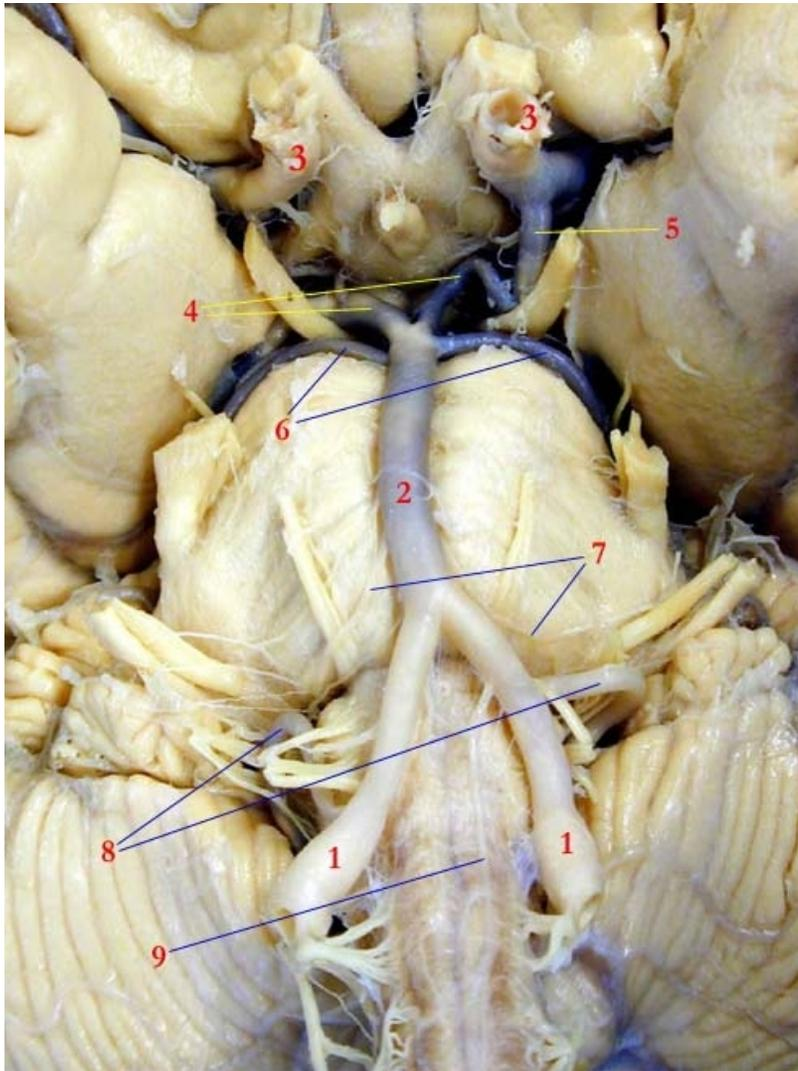

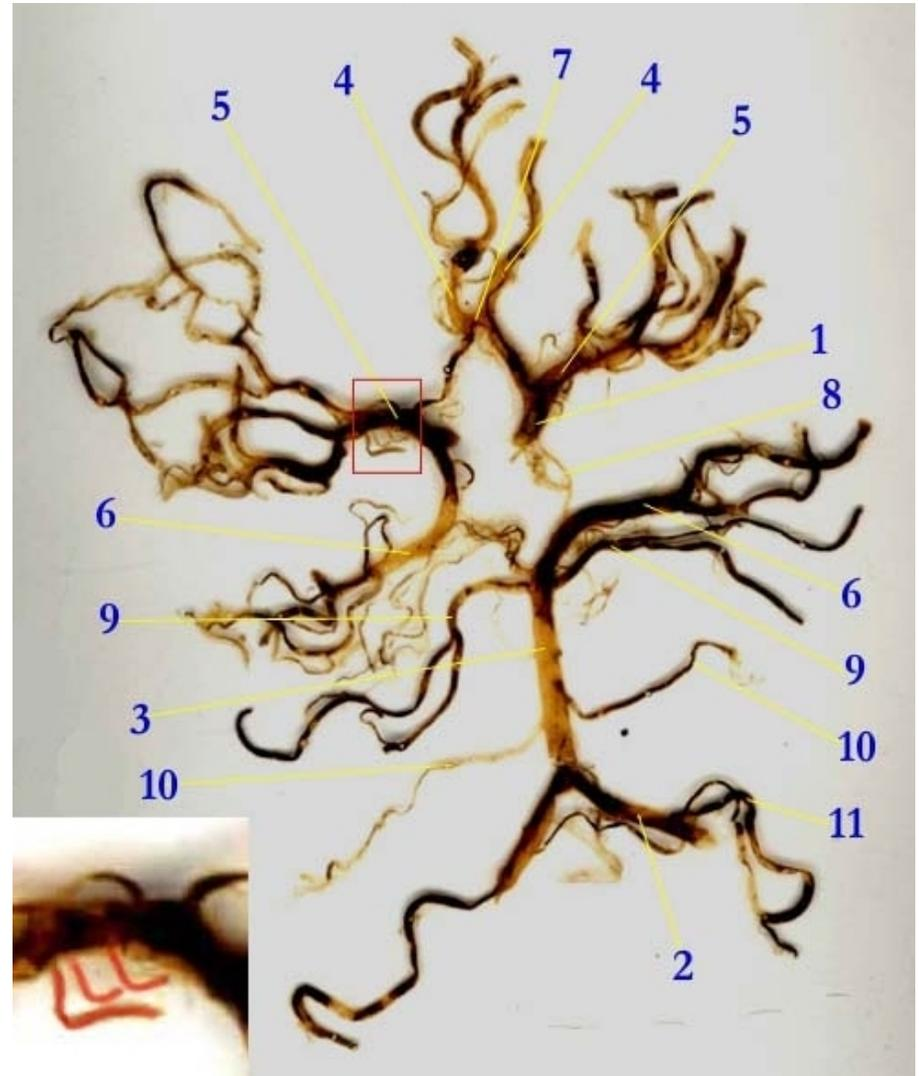

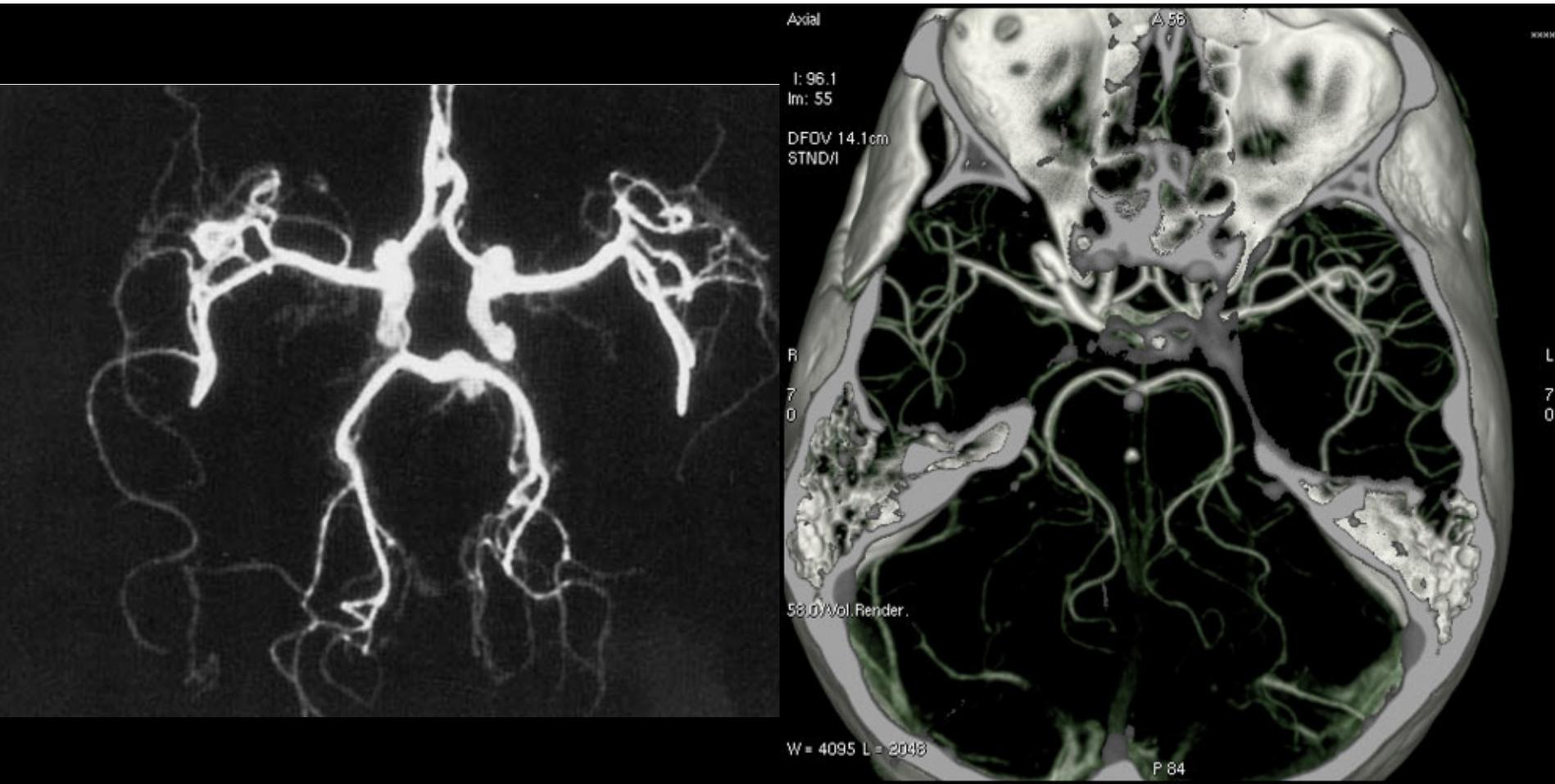

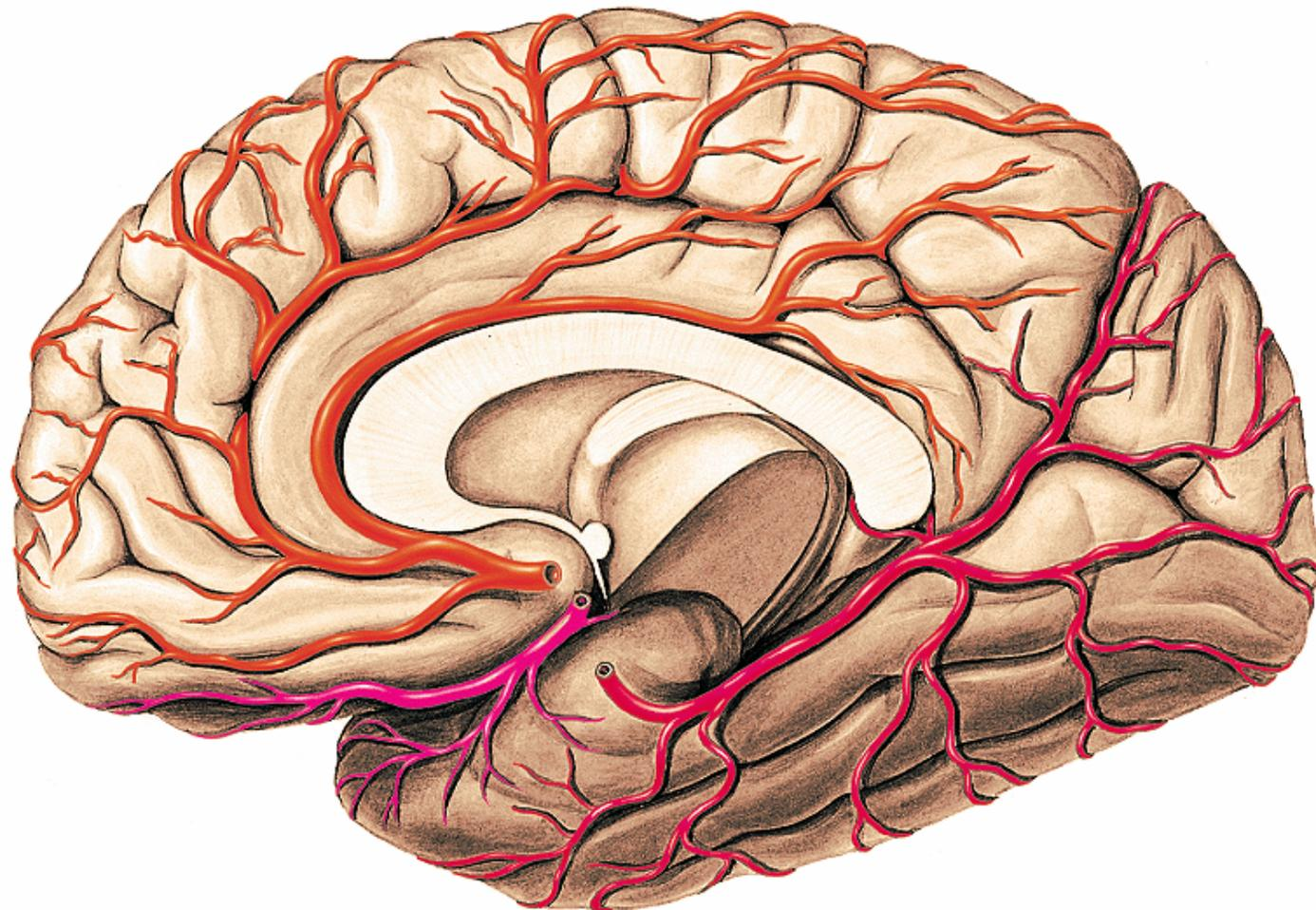

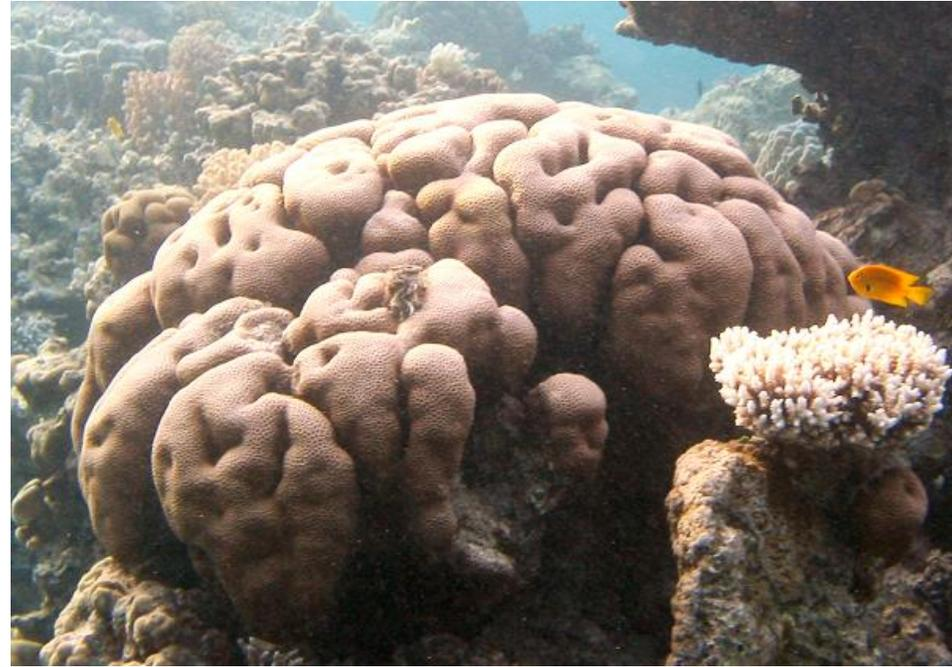

Danke für die Aufmerksamkeit  
und jetzt ab zur Präparation!